

European Heart Journal (2016) **37**, 2713–2721 doi:10.1093/eurheartj/ehw256

# Beneficial effects of long-acting nifedipine on coronary vasomotion abnormalities after drug-eluting stent implantation: The NOVEL study

Ryuji Tsuburaya<sup>1</sup>, Jun Takahashi<sup>1</sup>, Akihiro Nakamura<sup>2</sup>, Eiji Nozaki<sup>2</sup>, Masafumi Sugi<sup>3</sup>, Yoshito Yamamoto<sup>3</sup>, Tetsuya Hiramoto<sup>4</sup>, Satoru Horiguchi<sup>5</sup>, Kanichi Inoue<sup>6</sup>, Toshikazu Goto<sup>7</sup>, Atsushi Kato<sup>8</sup>, Tsuyoshi Shinozaki<sup>9</sup>, Eiko Ishida<sup>1</sup>, Satoshi Miyata<sup>1</sup>, Satoshi Yasuda<sup>10</sup>, and Hiroaki Shimokawa<sup>1</sup>\*, on behalf of the NOVEL Investigators<sup>†</sup>

<sup>1</sup>Department of Cardiovascular Medicine, Tohoku University Graduate School of Medicine, Sendai, Japan; <sup>2</sup>Iwate Prefectural Central Hospital, Morioka, Iwate, Japan; <sup>3</sup>Iwaki Kyoritsu General Hospital, Iwaki, Japan; <sup>4</sup>Oosaki Citizen Hospital, Osaki, Japan; <sup>5</sup>Hiraka General Hospital, Yokote, Japan; <sup>6</sup>South Miyagai Medical Center, Ookawara, Japan; <sup>7</sup>Yamagata Prefectural Central Hospital, Yamagata, Japan; <sup>8</sup>Sendai Open Hospital, Sendai, Japan; <sup>9</sup>Sendai Medical Center, Sendai, Japan; and <sup>10</sup>National Cerebral and Cardiovascular Center, Osaka, Japan

Received 22 April 2015; revised 26 April 2016; accepted 31 May 2016; online publish-ahead-of-print 28 June 2016

Aims	It is widely known that drug-eluting stents (DES) induce coronary vasomotion abnormalities. We have previously de- monstrated that chronic treatment with long-acting nifedipine suppresses coronary hyperconstricting responses in- duced by the first-generation DES (e.g. sirolimus- and pacritaxel-eluting stents) through inhibition of vascular inflammation in pigs. To examine whether this is also the case with the second-generation DES (everolimus-eluting stents, EES) in humans, the most widely used DES in the world, we conducted a prospective, randomized, multicentre trial, termed as the NOVEL Study.
Methods and results	We evaluated 100 patients with stable angina pectoris who underwent scheduled implantation of EES in the left coronary arteries. They were randomly assigned to receive either conventional treatments alone or additionally long-acting nifedipine (10–60 mg/day) ( $n = 50$ each). After 8–10 months, 37 patients in the control and 38 in the nifedipine group were examined for coronary vasoreactivity to intracoronary acetylcholine (ACh) by quantitative coronary angiography after 48-h withdrawal of nifedipine. Coronary vasoconstricting responses to ACh were significantly enhanced at the distal edge of EES compared with non-stented vessel ( $P = 0.0001$ ) and were significantly suppressed in the nifedipine group compared with the control group ( $P = 0.0044$ ). Furthermore, the inflammatory profiles were also improved only in the nifedipine group, which evaluated by serum levels of high-sensitivity CRP ( $P = 0.0001$ ) and adiponectin ( $P = 0.0039$ ).
Conclusions	These results indicate that DES-induced coronary vasomotion abnormalities still remain an important clinical issue even with the second-generation DES, for which long-acting nifedipine exerts beneficial effects associated with its anti-in-flammatory effects. Trial Registration: This study is registered at the UMIN Clinical Trial Registry (UMIN-CTR; ID=UMIN000015147).
Keywords	Drug-eluting stents • Coronary spasm • Calcium channel blockers

## Introduction

Drug-eluting stents (DES) have been widely used over the past decades with the marked reduction of in-stent restenosis (ISR) and need of revascularization after percutaneous coronary intervention (PCI).<sup>1</sup> However, the use of the first-generation sirolimus- and paclitaxel-eluting stents (SES/PES) raised several concerns about the safety issue, including late stent thrombosis (LST)<sup>2</sup> and impairment of coronary vasomotion.<sup>3-7</sup> Indeed, enhanced coronary vaso-constriction in response to intracoronary acetylcholine (ACh)<sup>4</sup> or

\* Corresponding author. Department of Cardiovascular Medicine, Tohoku University Graduate School of Medicine, Seiryo-machi, Aoba-ku, Sendai 980-8574, Japan. Tel: +81 22 717 7153, Fax: +81 22 717 7156; Email: shimo@cardio.med.tohoku.ac.jp

<sup>†</sup> For the list of investigators, see Supplementary material online.

Published on behalf of the European Society of Cardiology. All rights reserved. © The Author 2016. For permissions please email: journals.permissions@oup.com.

exercise stress<sup>3</sup> have been noted in the coronary segments adjacent to DES but not in those to bare-metal stents.<sup>3,4</sup> It has also been reported that severe coronary spasm at the stented vessel could cause serious adverse cardiac events in the chronic phase following DES implantation.<sup>7</sup> We have previously demonstrated that activation of Rho-kinase, a downstream effector of the small GTP-binding protein Rho, plays a central role in the molecular mechanism of coronary spasm<sup>8</sup> and DES-induced coronary hyperconstricting responses as well.<sup>5,6</sup> Recently, it has been shown that the second-generation DES succeeded in ameliorating the adverse effect of the firstgeneration SES or PES with resultant better clinical performance.<sup>9</sup> However, it remains to be elucidated whether the secondgeneration DES have actually resolved the problem of the firstgeneration SES/PES,<sup>10</sup> and if not, what medication is effective to ameliorate the DES-induced coronary vasomotion abnormalities.

Long-acting calcium channel blockers (CCBs) are widely used as the first-line agents for vasospastic angina (VSA).<sup>11</sup> Previous studies (e.g. ACTION and ENCORE trials) demonstrated that long-acting nifedipine exerted cardiovascular protective effects through inhibition of vascular inflammation and improvement of endothelial function.<sup>12,13</sup> Furthermore, we have recently reported that long-acting nifedipine suppresses PES-induced coronary hyperconstricting responses in pigs *in vivo* associated with improvement of PES-induced inflammatory changes and Rho-kinase activation.<sup>14</sup>

In the present study, we thus aimed to examine whether longacting nifedipine exerts the vasculoprotective effects on the coronary arteries implanted with the second-generation DES in patients with coronary artery disease (CAD) and also improves their longterm prognosis in a prospective, randomized, multicentre trial, termed as the NOVEL Study.

## Methods

The Nifedipine on Coronary Vascular Function after Drug-Eluting Stent Implantation (NOVEL) Study was a prospective, randomized, multicentre study and was conducted following the ethical principles in the Declaration of Helsinki (UMIN000015147). The study protocol was approved by each institutional ethics committee of the nine participating hospitals in Japan (Supplementary material online, p. 16–17).

#### Study design

We enrolled patients with stable angina pectoris aged  $\geq$  20 years who underwent scheduled implantation of everolimus-eluting stents (EES) in the left coronary arteries (LCA). The following patients were excluded: (i) acute coronary syndrome, (ii) VSA, (iii) heart failure with reduced ejection fraction (EF < 40%), (iv) severe liver and/or renal dysfunction, (v) intolerance to CCBs, and (vi) previous stent implantation in the target vessel. All patients were randomly assigned to either the control group treated with conventional therapies alone (aspirin, clopidogrel, renin-angiotensin system inhibitors (RASI), and statins) or the nifedipine group treated with additional long-acting nifedipine to the conventional therapies, with a 1:1 ratio through stratification by sex, age, baseline systolic blood pressure, and diabetes mellitus in each participating hospital. Primary endpoint was coronary vasoconstricting response to ACh in the coronary segments adjacent to EES. Secondary endpoints were defined as composite of major adverse cardiac events, including cardiac death, non-fatal myocardial infarction (MI), and target lesion or vessel revascularizations (TLR/TVR).

## Coronary vasomotor responses to intracoronary acetylcholine

At 8–10 months after EES implantation, coronary vasomotor responses to ACh were examined as previously reported in detail.<sup>6</sup> Long-acting nifedipine was discontinued at least 48 h before the study. Quantitative coronary angiography (QCA) was performed by two independent observers who were blinded to the assignment of patients. Coronary segments assessed by QCA included the stented segment (within 20 mm apart from proximal and distal stent edges) and a non-stented segment of LCA as a reference site.<sup>14</sup> Coronary vasomotor responses to ACh were quantified as per cent change in luminal diameter compared with that after intracoronary isosorbide dinitrate (ISDN).

#### Inflammatory and anti-inflammatory biomarkers

To clarify the effects of long-acting nifedipine on systemic inflammatory status, we measured serum levels of high-sensitivity C-reactive protein (hsCRP) and plasma levels of pentraxin-3 (PTX3) as inflammatory markers,<sup>15</sup> and adiponectin as an anti-inflammatory marker<sup>16</sup> at three times, including baseline, 3 and 8–10 months after PCI.

#### **Statistical analysis**

Based on the results of the previous studies,<sup>6,12-14</sup> we expected that adding long-acting nifedipine would achieve 10% reduction in coronary vasoconstricting responses to ACh compared with conventional therapies alone. The assumptions used for power calculations required a sample size of 37 patients per treatment group to provide 80% power (assuming an SD of 15.0%) to detect 10% difference in coronary vasoconstricting responses with a 5% type I error rate for a two-sided test. With an anticipated dropout rate of  $\sim$ 25%, enrolment of 50 patients per treatment group (100 randomized patients in total) was specified to provide an adequate number of patients for evaluable ACh provocation test. Continuous variables are expressed as mean  $\pm$  SD and categorical variables as percentages. Unpaired Student's t-test for normal distribution and Wilcoxon tests for asymmetric distribution were used to analyse differences in continuous variables.  $\chi^2$  test or Fisher's exact test was used for categorical variables. Comparisons of inflammatory and anti-inflammatory markers at three time points were performed with repeated measures analysis of variance following multiple comparisons by Turkey Honestly significant difference test. A P-value of < 0.05 was considered to be statistically significant (refer to Supplementary material for further information).

## Results

### **Patient flow and characteristics**

Between November 2011 and September 2013, a total of 146 patients who were eligible for the inclusion criteria and gave written informed consent were enrolled. In the present study, however, in accordance with the ethical committee recommendation, we turned the initially enrolled and randomized 100 patients into the objects of comparative evaluation. Flow chart of this study is shown in *Figure 1*. In both the control and the nifedipine groups, 50 patients were finally assigned. During the time between patient randomization and follow-up CAG, 12 patients in the control group and 11 in the nifedipine group dropped out because of adverse events, violation of the protocol for stent implantation or withdrawal of consent. Thus, follow-up CAG was performed in 38 patients in the control group and 39 in the nifedipine group; however, one patients in the

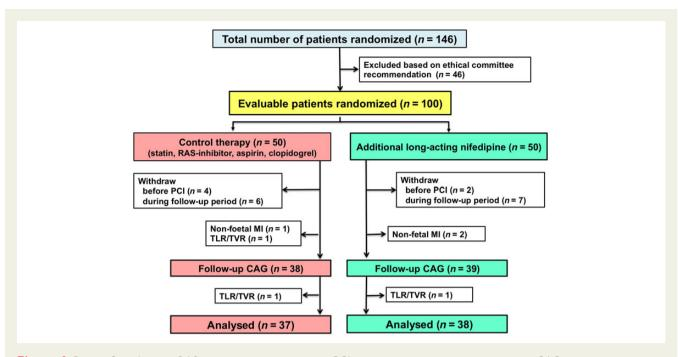

**Figure I** Patient flow diagram. RAS, renin–angiotensin system; PCI, percutaneous coronary intervention; CAG, coronary angiogram; MI, myocardial infarction; TLR, target lesion revascularization; TVR, target vessel revascularization.

each group needed TLR/TVR. Finally, coronary vasomotor responses to ACh were examined in 37 patients in the control and 38 in the nifedipine group (*Figure 1*). Patient characteristics and medications at baseline are summarized in *Table 1*. All data were comparable between the two groups. Moreover, we found no difference in mean blood pressure or heart rate at the follow-up study between the two groups (*Table 1*).

## Angiographic and procedural profiles

Angiographic and procedural characteristics are shown in *Table 2*. The nifedipine group tended to be implanted the EES in LAD more frequently compared with the control group, although statistically not significant. Although the stenotic severity of target lesion was slightly serious in the control group compared with the nifedipine group, the other lesion and procedural characteristics were all comparable between the two groups.

# Coronary vasomotor responses to intracoronary acetylcholine

Intracoronary ACh caused severe coronary spasm requiring immediate intracoronary ISDN administration more frequently in the control group (n = 19, 51.4%) compared with the nifedipine group (n = 9, 23.7%) (P = 0.0175) (Figure 2). Thus, not all patients received all three doses of ACh, seven in the control group (21.2%), and five in the nifedipine group (14.3%) received the initial and lowest dose of ACh (25µg) alone, while seven (23.3%) and four (12.1%) in the control and the nifedipine groups received the intermediate dose of ACh (50µg), respectively. Importantly, ACh-induced vasoconstriction at the segment distal to the EES was suppressed in the nifedipine group compared with the control group (Figure 2). Quantitative coronary angiography measurements for coronary vasomotor responses to ACh are summarized in Table 3 and Figures 3. Serial changes in the absolute value of minimum lumen diameter in the region of interest are also shown in Supplementary material online, Table S1 and Figure S1. The results are comparable with those with using %change in diameter at the selected point. Quantitative coronary angiography analysis showed that coronary vasoconstricting responses to ACh were significantly enhanced at the distal edge to the EES compared with the non-stented vessel in both groups. In subgroup analysis for LAD and LCX, although the constricting effect of ACh was more pronounced in the LAD, the per cent reduction of constriction following nifedipine treatment was comparable between the two arteries (LAD, 14.7  $\pm$  4.8% vs. LCX, 15.8  $\pm$  7.1%, P = 0.82) (Supplementary material online, Figure S2). Furthermore, increasing number of EES tended to correlate with greater vasoconstriction at the distal edge to EES in the control group, whereas no such tendency was noted in the nifedipine group (Supplementary material online, Figure S3). In contrast, no significant difference in response to ACh was noted between the proximal segments of EES and the nonstented vessel. Maximum coronary vasodilation to ISDN from baseline was comparable between the two groups (Table 3).

# Inflammatory and anti-inflammatory biomarkers

Serial changes in serum levels of inflammatory and anti-inflammatory biomarkers are shown in *Figure 4* and Supplementary material online, *Figure S4*. At baseline, there was no difference in the levels of adiponectin, hsCRP or PTX3 between the control and the nifedipine groups. When compared with baseline, the treatment

#### Table I Baseline characteristics

	Control (n = 37)	Nifedipine ( $n = 38$ )	P-value
Age	69.7 <u>+</u> 10.2	67.6 <u>+</u> 9.2	0.37
Male (%)	23 (62.2)	25 (65.8)	0.81
Hypertension, n (%)	28 (75.7)	33 (86.8)	0.25
Mean blood pressure (mmHg)			
At baseline	97.2 <u>+</u> 15.2	95.2 ± 13.8	0.55
At follow-up study	94.3 <u>+</u> 13.3	91.0 <u>+</u> 13.8	0.16
Heart rate (beat per minutes)			
At baseline	74.3 <u>+</u> 12.8	73.1 ± 12.5	0.79
At follow-up study	70.9 <u>+</u> 11.5	70.1 ± 12.1	0.54
Dyslipidaemia, n (%)	21 (56.8)	19 (50.0)	0.65
Diabetes merits, n (%)	18 (48.7)	19 (50.0)	1.0
Smoking, n (%)	7 (18.9)	11 (29.0)	0.42
Previous myocardial infarction, n (%)	12 (33.3)	10 (26.3)	0.61
Laboratory findings			
Triglyceride (mg/dL)	135.8 <u>+</u> 58.0	145.5 ± 72.1	0.84
LDL-cholesterol (mg/dL)	86.4 ± 24.3	82.0 ± 30.0	0.49
HDL-cholesterol (mg/dL)	49.8 ± 13.0	$51.0\pm20.4$	0.56
Total cholesterol (mg/dL)	161.9 ± 25.5	159.6 ± 32.1	0.67
White blood cell ( $\times 10^3/\mu L$ )	6178 <u>+</u> 1910	5876 ± 1360	0.63
Creatinine (mg/dL)	0.81 ± 0.18	0.81 ± 0.20	0.78
Baseline medications			
Statins, n (%)	35 (94.6)	38 (100.0)	0.24
RAS inhibitors, n (%)	33 (89.2)	35 (92.1)	0.72
β-blockers, n (%)	19 (51.4)	12 (31.6)	0.10
Nitrates, n (%)	13 (35.1)	15 (39.5)	0.86

Results are expressed as mean  $\pm$  SD.

RAS, renin-angiotensin system; LDL, low-density lipoprotein; HDL, high-density lipoprotein.

### Table 2 Procedural and angiographic findings

	Control $(n = 37)$	Nifedipine ( $n = 38$ )	P-value
Target lesion			
LAD	26 (70.3%)	33 (86.8%)	0.09
LCX	11 (29.7%)	5 (13.1%)	
Type B2/C lesion, <i>n</i> (%)	28 (75.7%)	27 (71.1%)	0.80
Number of stents/lesion	1.4 ± 0.6	$1.2 \pm 0.5$	0.38
Stent size (mm)	$2.9 \pm 0.3$	3.0 ± 0.4	0.23
Stent length (mm)	26.7 ± 11.7	27.4 <u>+</u> 13.0	0.87
Reference vessel diameter (mm)	2.50 ± 0.40	2.59 ± 0.40	0.39
Lesion MLD (mm)	0.92 ± 0.33	1.09 ± 0.33	0.03
% diamter stenosis (%)	63.5 ± 11.7	57.9 <u>+</u> 11.1	0.04
Lesion length (mm)	22.0 ± 12.4	19.5 ± 10.6	0.36
Acute gain (mm)	1.46 ± 0.39	1.30 ± 0.39	0.65
Late loss (mm)	$0.20\pm0.32$	0.11 ± 0.33	0.79

Results are expressed as mean  $\pm$  SD.

LAD, left anterior descending coronary artery; LCX, left circumflex coronary artery; MLD, minimum lumen diameter.

Stent diameter was calculated by averaging the diameters at the proximal edge, mid portion, and distal edge of the stented coronary artery.

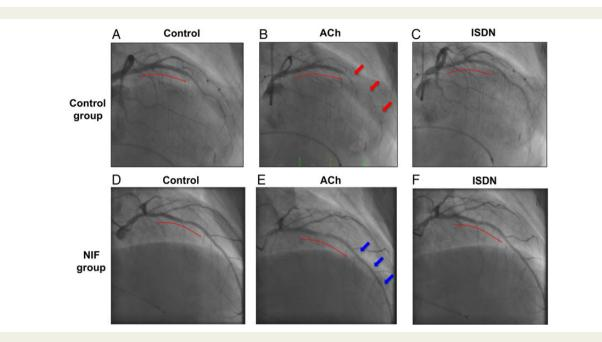

**Figure 2** Nifedipine attenuates everolimus-eluting stent-induced coronary hyperconstricting responses. Representative left coronary angiograms of a patient in the control group (A-C) and a patient of the nifedipine group (D-F), under control condition (A, D), after intracoronary acetylcholine (B, E) and isosorbide dinitrate (C, F). Red lines indicate the site of everolimus-eluting stent implantation. The angiogram after acetylcholine infusion in the control group (B) showed severe vasoconstriction along the distal segment adjacent to the stent (red arrows), whereas no severe vasoconstriction was noted in the nifedipine group (blue arrows) (E).

#### Table 3 % Changes in diameter response to acetylcholine

	Control	Nifedipine	P-value
ACh 25 μg i.c.	n = 33	n = 33	
Proximal edge (%)	$-22.7 \pm 20.8$	-17.8 ± 16.3	0.38
Distal edge (%)	$-42.2 \pm 19.1^{*}$	-28.1 ± 17.9**	0.0044
Non-stented vessel (%)	-20.5 ± 16.7	- 15.0 ± 16.0	0.29
ACh 50 μg i.c.	n = 30	n = 33	
Proximal edge (%)	-19.4 <u>+</u> 17.1	$-$ 16.5 $\pm$ 15.8	0.43
Distal edge (%)	$-43.9 \pm 23.5^{*}$	$-$ 27.6 $\pm$ 15.7 $^{+}$	0.0030
Non-stented vessel (%)	$-17.2 \pm 15.0$	$-16.3 \pm 16.8$	0.90
ACh 100 μg i.c.	n = 23	n = 29	
Proximal edge (%)	-23.8 ± 19.1	- 18.7 ± 14.3	0.21
Distal edge (%)	-43.9 ± 19.3*	-32.6 ± 16.7**	0.060
Non-stented vessel (%)	- 17.9 <u>+</u> 15.8	$-20.9 \pm 12.7$	0.31
ISDN	n = 37	n = 38	
Proximal edge (%)	22.8 ± 25.2	24.0 ± 22.9	0.47
Distal edge (%)	34.1 ± 34.2	27.6 ± 27.9	0.40
Non-stented vessel (%)	12.8 ± 15.1	14.6 ± 17.4	0.55

Results are expressed as mean  $\pm$  SD.

 $Change in diameter = {Lumen diameter (ACh) - lumen diameter (ISDN)}/lumen diameter (ISDN) × 100.$ 

\*P < 0.0005 vs. non-stented vessel; \*\* P < 0.01;  $^{\dagger}\mathrm{P}$  < 0.05.

ACh, acetylcholine; ISDN, isosorbide dinitrate.

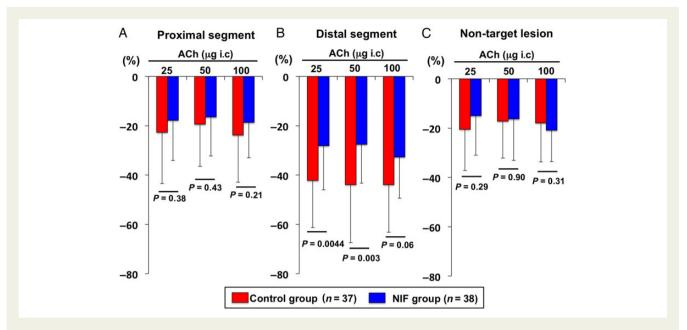

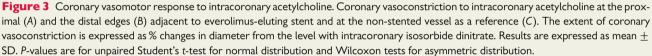

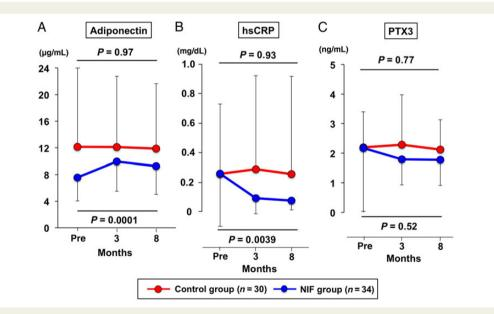

**Figure 4** Impact of long-acting nifedipine on inflammatory profiles. Time-course analysis for an anti-inflammatory marker, adiponectin (A), and inflammatory markers, high-sensitivity CRP (hsCRP) (B) and pentraxin-3 (PTX3) (C). Results are expressed as mean  $\pm$  SD. *P*-values are for repeated measure analysis of variance.

with long-acting nifedipine significantly increased adiponectin level (P = 0.0001) and decreased hsCRP level (P = 0.0039) during the follow-up period, whereas no such change was noted in the control group.

#### **Secondary endpoints**

During the study period, three patients in the control group (6.0%) and three in the nifedipine group (6.0%) had the secondary endpoints (Supplementary material online, *Table S2*). There was no

difference in the incidence of the secondary endpoints between the two groups (hazard ratio 1.0, 95% confidence interval 0.19–5.2, P = 1.0 vs. control).

## Discussion

The major findings of the present study were that (1) the issue of DES-induced coronary hyperconstricting responses still exists even in the era of EES, the current standard second-generation DES, especially at the distal segment adjacent to the stent, (2) treatment with long-acting nifedipine suppressed the EES-induced coronary hyperconstricting responses, and (3) systemic inflammatory profiles were improved by long-acting nifedipine, which may be involved in the beneficial effects of the CCB. To the best of our knowledge, this is the first study demonstrating that chronic treatment with long-acting nifedipine could ameliorate coronary vasomotion abnormalities induced by the second-generation DES in humans.

## Abnormal coronary vasoconstricting responses induced by the second-generation DES

The first-generation DES, such as SES and PES, have dramatically reduced the risk of ISR and have already been implanted in millions of patients in the world.<sup>1</sup> However, it was repeatedly shown that both SES and PES have the drawback of long-term durable polymer residues due to their non-biocompatible nature, causing the delayed structural<sup>17</sup> and functional healing<sup>3,6,18</sup> at the stented coronary segments with resultant LST and impaired coronary vasomotion.<sup>1</sup> Thus, the second-generation DES have been developed with biocompatible and bioabsorbance polymers.<sup>20</sup> Everolimus-eluting stent is currently the most widely used second-generation DES with biocompatible fluoropolymer and has been demonstrated to reduce adverse cardiac events including LST, non-fatal MI, and cardiac death compared with the first-generation DES, while maintaining similar inhibitory effects on ISR as the first-generation DES.<sup>9</sup> However, the information regarding the effect of EES on coronary vasomotion is limited, although it is widely used in the world.<sup>21</sup> Importantly, in the present study, the control group showed enhanced coronary vasoconstricting response to ACh with an average extent of 40%, which was similar to that observed with SES in our previous study.<sup>6</sup> This result suggests that DES-induced abnormal coronary vasomotion still remains unsolved even in the current era with the secondgeneration DES.

## Beneficial effects of long-acting nifedipine on DES-induced abnormal coronary vasomotion

In the present study, nifedipine was stopped at least 48 h before follow-up CAG. Although we did not directly measure plasma level of nifedipine, our previous animal study demonstrated that plasma level of nifedipine was negligible at 24 h after discontinuation.<sup>14</sup> Also, it was reported that accumulation of nifedipine in the aorta or femoral artery was >0.02  $\mu$ g/g-tissue, 1 day after discontinuation.<sup>22</sup> Thus, it is highly possible that residual nifedipine concentration in the stented coronary artery was negligible. Taken together,

the beneficial effects of long-acting nifedipine observed in the present study were not related to its direct inhibitory effects against coronary vasoconstriction but were mediated by its indirect vasculoprotective effects. In the present study, the hyperconstricting response to ACh at the distal edge to EES and the inhibitory effects of long-acting nifedipine tended to be more pronounced in LAD than in LCX. It is conceivable that the difference in the number of cases between LAD and LCX could account for the difference in the results.

## Possible mechanisms for the inhibitory effects of long-acting nifedipine on EES-induced coronary hyperconstricting responses

We have previously reported that inflammatory responses and thrombus formation are accelerated at the DES site of coronary arteries through activation of Rho-kinase.<sup>5</sup> The Rho/Rho-kinase pathway plays a central role in the molecular mechanism of coronary spasm through vascular smooth muscle cell hyperconstriction and the expression of Rho-kinase itself is increased by inflammatory stimuli in a positive manner.<sup>8</sup> Thus, it is conceivable that DES-induced inflammatory changes could enhance Rho-kinase activity with resultant coronary hyperconstricting responses.<sup>5,6,8</sup> In the present study, the hyperconstricting responses extended to the distal segment of the coronary artery from the stented site. We have recently demonstrated that the implantation of the firstgeneration DES, when compared with that of biolimus-eluting stent with bioabsorbable polymers, enhances adventitial vasa vasorum formation of the coronary artery and causes coronary hyperconstricting responses of the distal segment of the stent in pigs in vivo.<sup>23</sup> We consider that the same mechanism is involved in the case of EES implantation in humans as noted in the present study. Nifedipine has been shown to inhibit vascular inflammation through reduced production of pro-inflammatory cytokines and reactive oxygen species via peroxisome proliferator-activated receptorgamma, and the resultant up-regulation of NO synthesis.<sup>24-26</sup> Moreover, we have recently demonstrated that chronic treatment with long-acting nifedipine could suppress excess inflammatory changes at the DES site and decrease Rho-kinase expression and activities in pigs in vivo.<sup>14</sup> In the present study, since it was difficult to evaluate the local inflammation at the DES sites technically in humans, we measured systemically serum hsCRP and plasma PTX3 levels as inflammatory markers and serum adiponectin level as an anti-inflammatory one.<sup>15,16</sup> The results showed that additional administration of long-acting nifedipine significantly lowered hsCRP level and increased adiponectin level. Altered serum levels of inflammatory markers, such as elevated hsCRP and low adiponectin levels, have been implicated in coronary vasomotion abnormalities in patient with VSA.<sup>27</sup> Furthermore, elevated serum hsCRP level was significantly associated with increased risks of adverse cardiac events, including stent thrombosis, death and MI in patients implanted with DES.<sup>28</sup> Taken together, the vasculoprotective effects of long-acting nifedpine are mediated, at least in part, by inhibition of inflammatory responses that could activate the Rho-kinase pathway in the coronary arteries.

#### **Clinical implications**

Cobalt-chromium EES is regarded as the current standard device for PCI. Additionally, the first- and second-generation DES including EES have already been implanted in millions of patients with CAD in the world, enhancing coronary vasoconstricting responses at the DES sites. It has been reported that impaired coronary vasomotor function is associated with increased cardiovascular risks.<sup>29,30</sup> A recent study in Germany demonstrated that enhanced coronary vasoconstrictions represent frequent cardiac causes for ongoing/recurrent angina in patients with previous PCI and no significant ISR.<sup>31</sup> Additionally, it was also noted that DES implantation could delay recovery of reperfusion-induced coronary vasomotor dysfunction and left ventricular dysfunction after AMI.<sup>32</sup> These findings suggest that coronary vasomotor dysfunction induced by DES is an important clinical issue that could affect quality of life and cardiac function of patients implanted with DES. Thus, we need to develop adjunctive medical treatments, like long-acting nifedipine as demonstrated in the present study, which could ameliorate DES-induced impairment of coronary vasomotor function.

#### **Study limitations**

Several limitations should be mentioned for the present study. First, the present study used Xience  $V^{\ensuremath{\mathbb{B}}}$  and Promus^{TM} stents, commercially available in Japan during the enrolment period. Although EESs with new platforms are currently used, the drug-eluting system with durable polymers remains unchanged. Thus, our present findings should be applicable to the current clinical settings. Second, the information on the coronary vasomotor responses to ACh before and immediately after EES implantation was not available, since we did not perform ACh provocation tests before and immediately after stent implantation in the present study. However, no significant difference was found in vasomotor reactivity in the reference segment between the two groups. Third, several medications that could influence coronary vasomotion, such as statins, RASI, and β-blockers, were continued at the time of ACh test. However, the prescription rates of those were comparable between the two groups. Fourth, the high dropout rate of the randomized patients could influence the results of the present study. However, the ratio was confined to our assumption (25% dropout) and we finally analysed an adequate number of patients for evaluation of ACh provocation test. Additionally, as shown in Supplementary material online, Table S3, there was no difference in reasons for premature withdrawal and non-evaluability of the dropout patients between the two groups. Fifth, it is obvious that the sample size and the follow-up period of the present study were not enough to evaluate the impact of long-acting nifedipine on long-term prognosis of patients with EES. This point remains to be examined in future studies with a larger number of subjects and a longer follow-up period.

#### Conclusions

In the present study, we were able to demonstrate that DESinduced coronary vasomotion abnormalities still remains an important clinical issue even with the second-generation DES, for which long-acting nifedipine exerts beneficial effects associated with its anti-inflammatory effects in patients with CAD.

## **Authors' contributions**

S.M., R.T. performed statistical analysis. H.S. handled funding and supervision. R.T., A.N., E.N., M.S., Y.Y., T.H., S.H., K.I., T.G., A.K., T.S., E.I. acquired the data. H.S., S.Y., J.T. conceived and designed the research.

H.S., J.T., R.T. drafted the manuscript. H.S. made critical revision of the manuscript for key intellectual content.

## Supplementary material

Supplementary material is available at European Heart Journal online.

#### **Acknowledgements**

The authors thank all the members of the NOVEL Study investigators in each participating hospital. This study was supported in part by the grants-in-aid from the Ministry of Health, Labor, and Welfare and those from the Ministry of Education, Culture, Sports, Science, and Technology, Japan.

### **Funding**

This study was funded in part by Bayer Yakuhin Ltd. (Osaka, Japan) based on the research contract between the company and the Tohoku University Hospital. The company had no role in the study design, conduct of the study, data collection, data analysis, or preparation and submission of the manuscript.

**Conflict of interest:** H.S. has received lecture fees from Bayer Yakuhin Ltd (Osaka, Japan) and Daiichi Sankyo Co. Ltd. (Tokyo, Japan).

#### References

- Stone GW, Moses JW, Ellis SG, Schofer J, Dawkins KD, Morice MC, Colombo A, Schampaert E, Grube E, Kirtane AJ, Cutlip DE, Fahy M, Pocock SJ, Mehran R, Leon MB. Safety and efficacy of sirolimus- and paclitaxel-eluting coronary stents. *N Engl J Med* 2007;**356**:998–1008.
- Lagerqvist B, James SK, Stenestrand U, Lindback J, Nilsson T, Wallentin L. Longterm outcomes with drug-eluting stents versus bare-metal stents in Sweden. N Engl J Med 2007;356:1009–1019.
- Togni M, Windecker S, Cocchia R, Wenaweser P, Cook S, Billinger M, Meier B, Hess OM. Sirolimus-eluting stents associated with paradoxic coronary vasoconstriction. J Am Coll Cardiol 2005;46:231–6.
- Kim JW, Suh SY, Choi CU, Na JO, Kim EJ, Rha SW, Park CG, Seo HS, Oh DJ. Six-month comparison of coronary endothelial dysfunction associated with sirolimus-eluting stent versus paclitaxel-eluting stent. *JACC Cardiovasc Interv* 2008; 1:65–71.
- Shiroto T, Yasuda S, Tsuburaya R, Ito Y, Takahashi J, Ito K, Ishibashi-Ueda H, Shimokawa H. Role of Rho-kinase in the pathogenesis of coronary hyperconstricting responses induced by drug-eluting stents in pigs in vivo. J Am Coll Cardiol 2009; 54:2321–9.
- Aizawa K, Yasuda S, Takahashi J, Takii T, Kikuchi Y, Tsuburaya R, Ito Y, Ito K, Nakayama M, Takeda M, Shimokawa H. Involvement of Rho-kinase activation in the pathogenesis of coronary hyperconstricting responses induced by drug-eluting stents in patients with coronary artery disease. *Circ J* 2012;**76**:2552–2560.
- Takeda M, Shiba N, Takahashi J, Shimokawa H. A case report of very late stent thrombosis with peri-stent coronary artery aneurysm and stent-related coronary vasospasm. *Cardiovasc Interv Ther* 2013;28:272–278.
- Shimokawa H. 2014 Williams Harvey Lecture: importance of coronary vasomotion abnormalities -from bench to bedside. Eur Heart J 2014;35:3180–3193.
- Raber L, Juni P, Nuesch E, Kalesan B, Wenaweser P, Moschovitis A, Khattab AA, Bahlo M, Togni M, Cook S, Vogel R, Seiler C, Meier B, Windecker S. Long-term comparison of everolimus-eluting and sirolimus-eluting stents for coronary revascularization. J Am Coll Cardiol 2011;57:2143–2151.
- Hamilos M, Sarma J, Ostojic M, Cuisset T, Sarno G, Melikian N, Ntalianis A, Muller O, Barbato E, Beleslin B, Sagic D, De Bruyne B, Bartunek J, Wijns W. Interference of drug-eluting stents with endothelium-dependent coronary vasomotion: evidence for device-specific responses. *Circ Cardiovasc Interv* 2008;**1**:193–200.

- JCS Joint Working Group. Guidelines for diagnosis and treatment of patients with vasospastic angina (Coronary Spastic Angina) (JCS 2013). Circ J 2014;78: 2779–2801.
- Poole-Wilson PA, Lubsen J, Kirwan BA, van Dalen FJ, Wagener G, Danchin N, Just H, Fox KA, Pocock SJ, Clayton TC, Motro M, Parker JD, Bourassa MG, Dart AM, Hildebrandt P, Hjalmarson A, Kragten JA, Molhoek GP, Otterstad JE, Seabra-Gomes R, Soler-Soler J, Weber S. Effect of long-acting nifedipine on mortality and cardiovascular morbidity in patients with stable angina requiring treatment (ACTION trial): randomised controlled trial. *Lancet* 2004;**364**:849–857.
- Luscher TF, Pieper M, Tendera M, Vrolix M, Rutsch W, van den Branden F, Gil R, Bischoff KO, Haude M, Fischer D, Meinertz T, Munzel T. A randomized placebocontrolled study on the effect of nifedipine on coronary endothelial function and plaque formation in patients with coronary artery disease: the ENCORE II study. *Eur Heart J* 2009;**30**:1590–1597.
- Tsuburaya R, Yasuda S, Shiroto T, Ito Y, Gao JY, Aizawa K, Kikuchi Y, Ito K, Takahashi J, Ishibashi-Ueda H, Shimokawa H. Long-term treatment with nifedipine suppresses coronary hyperconstricting responses and inflammatory changes induced by paclitaxel-eluting stent in pigs in vivo: possible involvement of Rho-kinase pathway. *Eur Heart J* 2012;**33**:791–799.
- 15. Inoue K, Sugiyama A, Reid PC, Ito Y, Miyauchi K, Mukai S, Sagara M, Miyamoto K, Satoh H, Kohno I, Kurata T, Ota H, Mantovani A, Hamakubo T, Daida H, Kodama T. Establishment of a high sensitivity plasma assay for human pentraxin3 as a marker for unstable angina pectoris. Arterioscler Thromb Vasc Biol 2007;27:161–167.
- Otake H, Shite J, Shinke T, Watanabe S, Tanino Y, Ogasawara D, Sawada T, Hirata K, Yokoyama M. Relation between plasma adiponectin, high-sensitivity C-reactive protein, and coronary plaque components in patients with acute coronary syndrome. Am J Cardiol 2008;101:1–7.
- Finn AV, Nakazawa G, Joner M, Kolodgie FD, Mont EK, Gold HK, Virmani R. Vascular responses to drug eluting stents: importance of delayed healing. *Arterioscler Thromb Vasc Biol* 2007;27:1500–1510.
- Hofma SH, van der Giessen WJ, van Dalen BM, Lemos PA, McFadden EP, Sianos G, Ligthart JM, van Essen D, de Feyter PJ, Serruys PW. Indication of long-term endothelial dysfunction after sirolimus-eluting stent implantation. *Eur Heart J* 2006;27: 166–170.
- Maseri A, Beltrame JF, Shimokawa H. Role of coronary vasoconstriction in ischemic heart disease and search for novel therapeutic targets. *Circ J* 2009;**73**:394–403.
- Curcio A, Torella D, Indolfi C. Mechanisms of smooth muscle cell proliferation and endothelial regeneration after vascular injury and stenting: approach to therapy. *Circ* J 2011;75:1287–1296.
- Hamilos M, Ribichini F, Ostojic MC, Ferrero V, Orlic D, Vassanelli C, Karanovic N, Sarno G, Cuisset T, Vardas PE, Wijns W. Coronary vasomotion one year after drug-eluting stent implantation: comparison of everolimus-eluting and paclitaxel-eluting coronary stents. J Cardiovasc Transl Res 2014;**7**:406–412.
- Duhm B, Maul W, Medenwald H, Patzschke K, Wegner LA. Animal experiments on pharmacokinetic and biotransformation of radioactively labelled 4-(2'-nitrophenyl)-2,6-

dimethyl-1,4-dihydropyridine-3,5-dicarboxylic acid dimethyl ester. Arzneimittelforschung 1972;**22**:42–53 (in Germany).

- Nishimiya K, Matsumoto Y, Shindo T, Hanawa K, Hasebe Y, Tsuburaya R, Shiroto T, Takahashi J, Ito K, Ishibashi-Ueda H, Yasuda S, Shimokawa H. Association of adventitial vasa vasorum and inflammation with coronary hyperconstriction after drug-eluting stent implantation in pigs in vivo. *Circ J* 2015;**79**:1787–1798.
- Kitakaze M, Asanuma H, Takashima S, Minamino T, Ueda Y, Sakata Y, Asakura M, Sanada S, Kuzuya T, Hori M. Nifedipine-induced coronary vasodilation in ischemic hearts is attributable to bradykinin- and NO-dependent mechanisms in dogs. *Circulation* 2000;**101**:311–317.
- Fukuo K, Yang J, Yasuda O, Mogi M, Suhara T, Sato N, Suzuki T, Morimoto S, Ogihara T. Nifedipine indirectly upregulates superoxide dismutase expression in endothelial cells via vascular smooth muscle cell-dependent pathways. *Circulation* 2002;**106**:356–361.
- Eto Y, Shimokawa H, Fukumoto Y, Matsumoto Y, Morishige K, Kunihiro I, Kandabashi T, Takeshita A. Combination therapy with cerivastatin and nifedipine improves endothelial dysfunction after balloon injury in porcine coronary arteries. *J Cardiovasc Pharmacol* 2005;46:1–6.
- Tsujita K, Sakamoto K, Kojima S, Kojima S, Takaoka N, Nagayoshi Y, Sakamoto T, Tayama S, Kaikita K, Hokimoto S, Sumida H, Sugiyama S, Nakamura S, Ogawa H. Coronary plaque component in patients with vasospastic angina: a virtual histology intravascular ultrasound study. Int J Cardiol 2013;**168**:2411–2415.
- Park DW, Yun SC, Lee JY, Kim WJ, Kang SJ, Lee SW, Kim YH, Lee CW, Kim JJ, Park SW, Park SJ. C-reactive protein and the risk of stent thrombosis and cardiovascular events after drug-eluting stent implantation. *Circulation* 2009;**120**: 1987–1995.
- 29. von Mering GO, Arant CB, Wessel TR, McGorray SP, Bairey Merz CN, Sharaf BL, Smith KM, Olson MB, Johnson BD, Sopko G, Handberg E, Pepine CJ, Kerensky RA, National Heart, Lung, and Blood Institute. Abnormal coronary vasomotion as a prognostic indicator of cardiovascular events in women: results from the National Heart, Lung, and Blood Institute-Sponsored Women's Ischemia Syndrome Evaluation (WISE). *Circulation* 2004;**109**:722–725.
- Schächinger V, Britten MB, Zeiher AM. Prognostic impact of coronary vasodilator dysfunction on adverse long-term outcome of coronary heart disease. *Circulation* 2000;**101**:1899–1906.
- Ong P, Athanasiadis A, Perne A, Mahrholdt H, Schäufele T, Hill S, Sechtem U. Coronary vasomotor abnormalities in patients with stable angina after successful stent implantation but without in-stent restenosis. *Clin Res Cardiol* 2014;**103**: 11–19.
- Obata JE, Nakamura T, Kitta Y, Kodama Y, Sano K, Kawabata K, Saitoh Y, Fujioka D, Kobayashi T, Yano T, Watanabe Y, Watanabe K, Kugiyama K. Treatment of acute myocardial infarction with sirolimus-eluting stents results in chronic endothelial dysfunction in the infarct-related coronary artery. *Circ Cardiovasc Interv* 2009;2: 384–391.